Supplementary Material:

Warfarin mouse

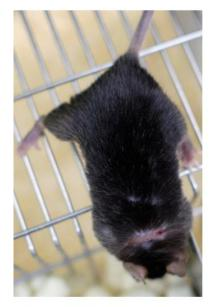

MK-7 mouse

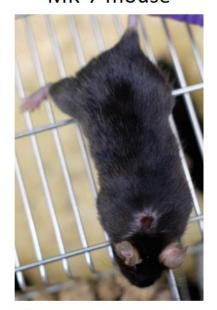

Control mouse



Figure S1. Ulcerative dermatitis. Images of skin lesions suggestive of ulcerative dermatitis developed by the mice from the Warfarin, MK-7, and control group. There was no abnormal bleeding observed in the lesions of the mouse from the Warfarin group, when compared with the other two animals.