



# **Carbon Dioxide Laser Vulvovaginal Rejuvenation: A** Systematic Review

Tassahil Messas<sup>1</sup>, Achraf Messas<sup>2</sup> and George Kroumpouzos<sup>3,4,5,\*</sup>

- <sup>1</sup> Department of Dermatology, University Hospital Centre, University of Constantine III, Constantine 25000, Algeria; tassahil.messas@gmail.com
- <sup>2</sup> Faculty of Medicine, CHU Annaba, Badji Mokhtar University, Annaba 23000, Algeria; messas.achraf@gmail.com
- <sup>3</sup> Department of Dermatology, Alpert Medical School, Brown University, Providence, RI 02903, USA
- <sup>4</sup> Department of Dermatology, Medical School of Jundiaí, São Paulo 13201-550, Brazil
- <sup>5</sup> GK Dermatology, PC, South Weymouth, MA 02190, USA
- \* Correspondence: gk@gkderm.com

Abstract: Genitourinary syndrome of menopause (GSM) causes significant symptomatic aggravation that affects the quality of life (QoL). Vulvovaginal atrophy (VVA), the hallmark of GSM, is managed with topical non-hormonal therapy, including moisturizers and lubricants, and topical estrogen application. Patients not responding/being unsatisfied with previous local estrogen therapies are candidates for a noninvasive modality. Carbon dioxide (CO<sub>2</sub>) laser therapy, especially the fractionated type (FrCO<sub>2</sub>), has drawn considerable attention over the past two decades as a non-invasive treatment for GSM. This systematic review describes the accumulated evidence from 40 FrCO<sub>2</sub> laser studies (3466 participants) in GSM/VVA. MEDLINE, Scopus and Cochrane databases were searched through April 2021. We analyze the effects of FrCO<sub>2</sub> laser therapy on symptoms, sexual function, and QoL of patients with GSM/VVA. As shown in this review, FrCO<sub>2</sub> laser therapy for GSM shows good efficacy and safety. This modality has the potential to advance female sexual wellness. Patient satisfaction was high in the studies included in this systematic review. However, there is a lack of level I evidence, and more randomized sham-controlled trials are required. Furthermore, several clinical questions, such as the number of sessions required that determine cost-effectiveness, should be addressed. Also, whether FrCO<sub>2</sub> laser therapy may exert a synergistic effect with systemic and/or local hormonal/non-hormonal treatments, energy-based devices, and other modalities to treat GMS requires further investigation. Lastly, studies are required to compare FrCO<sub>2</sub> laser therapy with other energy-based devices such as erbium: YAG laser and radiofrequency.

**Keywords:** genitourinary syndrome of menopause; vaginal atrophy; vulvovaginal atrophy; atrophic vaginitis; vaginal rejuvenation; vulvovaginal rejuvenation; carbon dioxide laser; vaginal laser therapy

# 1. Introduction

# 1.1. Genitourinary Syndrome of Menopause (GSM)

The female genital and lower urinary tracts share the exact embryologic origin and respond to estrogen [1]. GSM is a chronic condition that affects the vulva, vagina, and lower urinary tract [2]. The revised nomenclature replaces the terms vulvovaginal atrophy (VVA), urogenital atrophy, and atrophic vaginitis [2]. GSM is diagnosed based on symptoms and pelvic examination. Laboratory findings, in particular vaginal pH, can be helpful. GSM symptomatology results from estrogen decline in the vaginal mucosa that reduced epithelial thickness, lamina propria, and muscular layer, as well as connective tissue changes, i.e., decreased collagen and elastin content and decreased blood flow. These effects make the vulvovaginal tissues vulnerable to trauma during "sexual intercourse" and gynecology examination [3,4].



Citation: Messas, T.; Messas, A.; Kroumpouzos, G. Carbon Dioxide Laser Vulvovaginal Rejuvenation: A Systematic Review. *Cosmetics* **2021**, *8*, 56. https://doi.org/10.3390/ cosmetics8030056

Academic Editor: Enzo Berardesca

Received: 29 April 2021 Accepted: 18 June 2021 Published: 22 June 2021

**Publisher's Note:** MDPI stays neutral with regard to jurisdictional claims in published maps and institutional affiliations.



**Copyright:** © 2021 by the authors. Licensee MDPI, Basel, Switzerland. This article is an open access article distributed under the terms and conditions of the Creative Commons Attribution (CC BY) license (https:// creativecommons.org/licenses/by/ 4.0/). Genital dryness is the most frequent and bothersome symptom [5]. In sexually active women, the main complaints are decreased lubrication and dyspareunia [6]. Physical findings include low resilience, vaginal pallor, fragile walls, absence of hymenal remnants, and flattening of the vagina walls [2,7,8]. Vulvar manifestations include thinning of tissue, with increased vulnerability to minimal contact, burning sensation, and itching [9]. Urinary symptoms include painful urination, urinary urgency, urge and stress urinary incontinence (SUI), and repeated urinary tract infections [4,10].

## 1.2. Vulvovaginal Rejuvenation

Vaginal rejuvenation refers to procedures that primarily reduce the width of the vagina for reasons of function and well-being [11]. Vaginal rejuvenation has been gaining interest and popularity as a tool to restore vaginal anatomy and function and address both aesthetic and functional issues [12,13]. Emerging noninvasive procedures for ameliorating symptoms of GSM include energy-based devices, such as lasers and radiofrequency (RF), and injectable agents, such as fillers and platelet-rich plasma (PRP) therapy [14]. Among these techniques, fractionated CO<sub>2</sub> (FrCO<sub>2</sub>) laser (10,600 nm) technology is a therapeutic approach for GSM, and there is a wide range of commercially available FrCO<sub>2</sub> laser devices advertised for this indication. However, no CO<sub>2</sub> laser device has been granted FDA approval for GSM. The treatment aims at restoring premenopausal vaginal function [14,15].

The American College of Obstetricians and Gynecologists' (ACOG) committee opinion on vaginal "rejuvenation" indicated that it is not "medically indicated" due to a lack of evidence regarding effectiveness and safety [16]. Additionally, the Royal Australian and New Zealand College of Obstetricians and Gynecologists disapproved of the conduction of vaginal surgery or laser practices, lacking evidence supporting effectiveness and safety, other than well-conducted clinical trials [17]. Furthermore, the US Food and Drug Administration (FDA) released a strict warning about the utilization of "energy-based devices" to alter vaginal tissue; it insisted that such practices could severely hurt women and more robust data are required [18]. Nevertheless, the FDA warning did not include sufficient data to address safety or efficacy [13].

# 1.3. Study Objectives and Design

The aim of this systematic review is to assess the available evidence regarding the safety and efficacy of  $FrCO_2$  laser therapy in vulvovaginal rejuvenation. The population is peri- and postmenopausal women with symptoms and clinical signs of GSM, with/without a history of breast or gynecological cancer. The intervention is  $FrCO_2$  laser treatment of vaginal and/or vulvar tissue. Furthermore, we searched for studies comparing this intervention to other GSM/VVA therapies such as topical estrogen, lubricant, pelvic floor exercise, and other energy-based modalities. The outcomes were subjective, objective, or cosmetic.

## 2. Methods

We conducted an evidence-based, systematic review of  $CO_2$  laser studies for GSM/VVA following the *Preferred Reporting Items for Systematic Reviews and Meta-analysis* (PRISMA) guidelines in April 2021. We searched for articles in MEDLINE, Scopus, and Cochrane databases using the search items 'genitourinary syndrome menopause' OR 'vulvovaginal atrophy' OR 'atrophic vaginitis' AND 'laser therapy' OR 'carbon dioxide laser'.

Inclusion criteria were: articles in full text, articles in English language, articles that assess the efficacy of  $FrCO_2$  laser therapy in the management of peri and postmenopausal women with signs and symptoms of GSM/VVA, and sample size > 15 patients. The length of follow up was any period. Studies comparing this intervention with other therapies such as topical estrogen, vaginal lubricant, pelvic floor exercise, or other energy-based modalities were included.

Exclusion criteria were: small sample size (<15 patients), review articles, opinion letters, studies focusing on other lasers or RF, urinary incontinence such as SUI, or pelvic

organ prolapse. The risk of bias in individual studies was assessed at study and outcome levels, and studies with a high risk of bias were excluded. Studies were screened by title and abstract, and the entire text of the collected studies was reviewed. Also, 12 articles were added from a hand search of the reference lists of the eligible publications. All authors reviewed the eligible articles and evaluated the study design and risk of bias. Disagreements among authors were discussed until a consensus was reached.

Data recorded were: name of first author, year of publication, name of laser device, type of study, number and characteristics of participants, therapeutic protocol, follow up period, side effects, and primary and secondary outcomes. Primary outcomes included a subjective evaluation of GSM/VVA symptoms (dryness, dyspareunia, itching, burning, frequency and urgency of urination, dysuria, burning sensation when urinating) and objective assessment of GSM/VVA clinical signs. Secondary outcomes included an assessment of sexual function and quality of life (QoL) and cosmetic outcome.

#### 3. Results

The flow chart of study selection is shown in Figure 1. Forty studies with a total of 3466 participants were eligible [19–58]. Major characteristics and outcomes of the eligible studies are shown in Table 1. The studies are randomized clinical trials (RCTs) (n = 5) [37,46,47,54,57], prospective cohort (n = 26), retrospective (n = 8), and case series (n = 1). High quality (level II) evidence was included in 26 studies [19–22,24–32,34–36,38,41,45,48,49,51–53,55,56]. Eight studies included level III evidence [23,33,39,40,42,44,50,58]. In a handful of studies FrCO<sub>2</sub> was compared to vaginal estrogen cream and/or vaginal lubricant [37,46,47]. Seven studies included breast cancer survivors (BCS) [23,24,36,39,40,45,58]. Only 4 studies evaluated the aesthetic outcome of CO<sub>2</sub> laser therapy on GSM patients [22,27,30,41]. Up to 3 sessions 4–6 weeks apart were performed. Twenty-eight studies (70%) included  $\leq$ 6 months follow-up and only 11 studies (27.5%) included  $\geq$ 12 months follow-up.

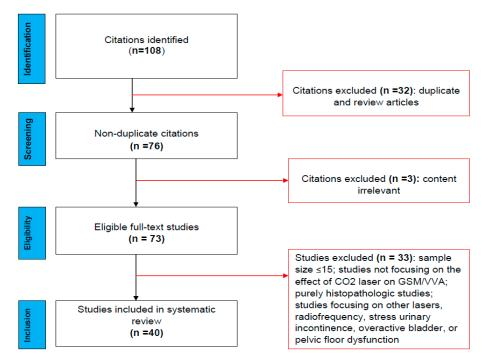

Figure 1. Folw diagram of literature search and study selection.

First Author, Year [ref]	Device Name	Study Type, Participants	Level of Evidence	Efficacy	Follow-up (mos)	Adverse Effects
Salvatore et al. 2014 [19]	SmartXide2 V2LR, Monalisa Touch	Prospective cohort (VVA), n = 15	П	Dyspareunia impr ( $p < 0.001$ ), other VVA symptoms ( $p < 0.05$ ); VHIS ( $p < 0.001$ ): FSFI in all domains ( $p < 0.001$ ); SF-12: physical ( $p < 0.001$ ), mental ( $p = 0.048$ )	3	None
Salvatore et al., 2014 [20]	SmartXide2 V2LR, Monalisa Touch	Prospective cohort (VVA), n = 50	Π	Vaginal dryness, burning, itching, dyspareunia impr ( $p < 0.001$ ); VHIS and SF-12 ( $p < 0.001$ ); 84% of pts satisfied	3	None
Salvatore et al., 2014 [21]	SmartXide2 V2LR, Monalisa Touch	Prospective cohort (GSM), n = 77	П	VVA symptoms impr ( $p < 0.001$ ); total FSFI ( $p < 0.001$ ); SF-12: physical ( $p = 0.013$ ), mental ( $p = 0.001$ ); 17/20 pts able to resume sexual function	3	None
Perino et al. 2015 [22]	SmartXide2 V2LR, Monalisa Touch	Prospective cohort (GSM), n = 48	Π	Impr vaginal dryness, burning, itching, dyspareunia (all $p < 0.0001$ ); 91.7% of pts "satisfied" or "very satisfied"; cosmetic outcome: complete vaginal resurfacing at 1-mo fu	1	None
Pagano et al. 2016 [23]	SmartXide2 V2LR, Monalisa Touch	Retrospective cohort (VVA), n = 26, BCS	Ш	Impr dyspareunia, dryness, itching, sensitivity during sexual intercourse (p < 0.0001)	1	None
Pieralli et al. 2016 [24]	SmartXide2 V2LR, Monalisa Touch	Prospective cohort (VVA), n = 50, BCS	Π	Impr dyspareunia ( $p < 1.86 \times 10^{-22}$ ), VHIS ( $p < 0.0001$ ); 52% pts satisfied at 11 mos	≤25	None
Pitsouni et al., 2016 [25]	SmartXide2 V2LR, Monalisa Touch	Prospective cohort (GSM), n = 53	Π	Impr dyspareunia, dryness, burning, itching, dysuria, VMV, VHIS, FSFI; satisfaction with procedure impr (PGI-I)	3	Mild irritation of the introitus.
Sokol et Karram, 2016 [26]	SmartXide2 V2LR, Monalisa Touch	Prospective cohort (VVA), n = 30 (3 lost at fu)	п	Impr burning sensation ( $p = 0.018$ ), itching ( $p = 0.001$ ), vaginal dryness ( $p < 0.001$ ), dyspareunia ( $p < 0.001$ ), dysuria ( $p < 0.035$ ), VHIS & FSFI ( $p < 0.001$ ); 96% of pts "satisfied" or "extremely satisfied"	3	Mild-to-moderate pain, minimal bleeding.

**Table 1.** CO<sub>2</sub> laser studies for vulvovaginal rejuvenation.

First Author, Year [ref]	Device Name	Study Type, Participants	Level of Evidence	Efficacy	Follow-up (mos)	Adverse Effects
Arroyo, 2017 [27]	CO <sub>2</sub> RE Intima	prospective cohort (VVA), n = 21 perimenopausal	Ш	VHI impr ( <i>p</i> < 0.01); "sexual gratification" increased; all pts satisfied; impr "vaginal rejuvenation" (94%)	8	Mild discomfort, itching (most common).
Athanasiouet al, 2017 [28]	SmartXide2 V2LR, Monalisa Touch	Prospective cohort (GSM), n = 55	Ш	Impr dyspareunia, dryness, VHIS (adjusted <i>p</i> < 0.001); 41% of pts regained normal sexual activity	1	Mild irritation of the introitus.
Behnia-Willison et al., 2017 [29]	SmartXide2 V2LR, Monalisa Touch	Prospective cohort (GSM), n = 102	П	Impr GSM symptoms ( $p < 0.001$ ); sexual function scores impr over time ( $p = 0.005$ ), including dyspareunia ( $p = 0.002$ ), sexual issues ( $p = 0.001$ )	24	Post-coital UTIs, vaginal discharge/infection, postmenopausal bleeding, lower pelvic pain
Filippini, et al. 2017 [30]	SmartXide2 V2LR, Monalisa Touch	Prospective cohort (VVA), n = 386 postmenopausal	П	Complete improvement of dryness, vaginal introitus pain, burning sensation, dyspareunia, itching, soreness after 3 Rxs; cosmetic effect "hypertrophic vulvar dystrophy" after 1st Rx and at 1-mo fu	12	Mild burning, discomfort during probe movement, minimum blood–serum secretions for 1–2 days, vulvar pain
Pagano et al. 2017 [31]	The FemiLift CO <sub>2</sub> Laser.	Prospective cohort (VVA), n = 33, postmenopausal; VVA (n = 16) and/or SUI (n = 17)	Ш	Dryness, burning, dyspareunia, VHIS impr (p < 0.01); 90 % of pts satisfied with procedure, reported impr QoL	3	None
Pieralli et al. 2017 [32]	SmartXide2 V2LR, Monalisa Touch	Prospective cohort (VVA), n = 184 (128 spontaneous & 56 oncological menopause)	Ш	At 12, 18, 24 mos: 72%, 63%, 25% of pts satisfied, respectively; between 18–24 mos: decrease in patient satisfaction	24	None
Pitsouni et al., 2017 [33]	SmartXide2 V2LR, Monalisa Touch	Retrospective case-control (GSM), n = $50$ , 30-W (n = 25) vs. 40-W (n = 25)	III	Impr dyspareunia, dryness, itching/burning, FSFI, VMV, VHIS (all <i>p</i> < 0.001); no differences between 30- and 40-W power groups	1	Mild irritation, burning sensation at the introitus.

Table 1. Cont.

First Author, Year [ref]	Device Name	Study Type, Participants	Level of Evidence	Efficacy	Follow-up (mos)	Adverse Effects
Siliquini et al. 2017 [34]	SmartXide2 V2LR, Monalisa Touch	Prospective cohort (VVA), n = 87 postmenopausal	П	VAS, VHI, VVHI impr at end of Rx and during fu ( $p < 0.001$ ); DIVA impr ( $p < 0.001$ ); 37.7% of pts very satisfied, 52.9% satisfied	15	None
Sokol et Karram, 2017 [35]	SmartXide2 V2LR, Monalisa Touch	Prospective cohort (GSM), n = 30	Ш	Pain ( $p = 0.01$ ), burning sensation ( $p = 0.007$ ), itching ( $p = 0.002$ ), vaginal dryness ( $p < 0.0001$ ), dyspareunia ( $p < 0.0001$ ), VHIS ( $p < 0.0001$ ), FSFI ( $p < 0.0001$ ) impr; no difference in SF-12; 92% of pts "satisfied" or extremely satisfied at 12-mo fu	12	Mild to moderate pain following therapy and minimal bleeding
Becorpi et al. 2018 [36]	SmartXide2 V2LR, Monalisa Touch	Prospective cohort (GSM), n = 20, BCS	Ш	Impr VHIS ( $p = 0.000$ ), VRS ( $p$ range: 0.000–0.012), FSFI ( $p = 0.003$ ); no difference in FSDSr ( $p = 0.074$ )	1	Not specified
Cruz et al. 2018 [37]	SmartXide2 V2LR, Monalisa Touch	RCT (GSM), n = 45, CO <sub>2</sub> (n = 15) vs. vaginal estriol (n = 15) vs. CO <sub>2</sub> + vaginal estriol (n = 15) comparison	I	All groups: VHIS impr ( $p < 0.01$ ); laser + estriol group, and laser only group: impr dryness ( $p < 0.001$ ), dyspareunia ( $p =$ 0.009), burning ( $p = 0.002$ ); estriol group: dryness ( $p < 0.001$ ); laser + estriol group: total FSFI impr ( $p = 0.02$ )	5	None
Eder, 2018 [38]	AcuPulse System, FemTouch Handpiece	Prospective cohort (VVA), n = 28 postmenopausal	Ш	VHIS and most VVA symptoms impr ( $p < 0.05$ ) at 1-mo post-first Rx and during fu; FSFI ( $p < 0.05$ )	6	Vaginal bleeding (one episode)
Gittens et Mullen, 2018 [39]	SmartXide2 V2LR, Monalisa Touch	Retrospective observational (GSM), n = 25, postmenopausal (n = 17), BCS (n = 8)	111	Impr VVA symptoms, FSDS-R, total FSFI, and all FSFI domains post-3 Rxs; no difference in sexual function improvement between postmenopausal pts and BCS treated with endocrine Rx	1.5	Not specified
Pagano et al., 2018 [40]	SmartXide2 V2LR, Monalisa Touch	Retrospective cohort (VVA), n = 82, BCS	III	Sensitivity during sexual intercourse, Impr vaginal dryness, itching, dyspareunia, dysuria ( $p < 0.001$ for all), bleeding, probe insertion ( $p = 0.001$ for both), movement-related pain ( $p = 0.011$ )	1	Persistent discomfort (3 pts discontinued Rx)

Table 1. Cont.

First Author, Year [ref]	Device Name	Study Type, Participants	Level of Evidence	Efficacy	Follow-up (mos)	Adverse Effects
Samuels et Garcia, 2018 [41]	CO <sub>2</sub> RE Intima	Prospective cohort (VVA), n = 40 postmenopausal	Ш	Vaginal dryness, itching, dyspareunia impr ( $p < 0.05$ ), VHIS ( $p < 0.001$ ), FSFI ( $p < 0.001$ ); 50% of pts "very satisfied"; cosmetic outcome: improvement in labial and vulvar tissue	12	Itching, swelling, vulvar discomfort, burning on urination, vaginal fungal infection.
Athanasiou et al. 2019 [42]	SmartXide2 V2LR, Monalisa Touch	Retrospective cohort (GSM), n = 94	III	Vaginal dryness, dyspareunia impr (p < 0.001 for both), FSFI: (p < 0.001); no difference between 4 and 5 Rxs	12	None
Eder, 2019 [43]	AcuPulse System, FemTouch Handpiece	Case series (VVA), n = 20	IV	VHIS, VAS, total FSFI impr ( $p < 0.05$ ); 90% of pts were satisfied	24	None
Filippini et al., 2019 [44]	SmartXide2 V2LR, Monalisa Touch	Retrospective cohort (GSM), n = 645	111	Dyspareunia, vaginal orifice pain, dryness, itching, burning impr (p < 0.0001)	1	None
Pearson et al., 2019 [45]	SmartXide2 V2LR, Monalisa Touch	Prospective cohort., n = 26 (postmenopausal BCS with VVA)	11	Vaginal dryness, itching, dyspareiunia, dysuria ( $p < 0.001$ ), burning ( $p = 0.003$ ), total FSFI impr ( $p \le 0.001$ )	3	Not specified.
Politano, et al., 2019 [46]	SmartXide2 V2LR, Monalisa Touch	RCT (GSM), n = 72, CO <sub>2</sub> laser vs. vaginal promestriene vs. vaginal lubricant comparison	Ι	VHIS, VMI significantly higher in laser group than promestriene cream and vaginal lubricant ( $p < 0.001$ ); FSFI: impr desire and lubrication domains in laser group; total FSFI: no differences among groups	3.5	None
Paraiso et al., 2019 [47]	SmartXide2 V2LR, Monalisa Touch	RCT (GSM), n = 69 (7 lost at follow up); laser (n = 30) vs. estriol cream (n = 32) comparison	1	Laser group: 85.5% of pts "better" or "much better", 78.5% "satisfied" or "very satisfied"; estriol cream group: 70% "better or "much better", and 73.3% "satisfied or very satisfied"; FSFI did not differ between groups; high vaginal maturation in estriol group ( <i>p</i> = 0.02)	6	None
Tovar-Huamani et al. 2019 [48]	SmartXide2 V2LR, Monalisa Touch	Prospective cohort (GSM), n = 60	П	Impr vaginal dryness, itching, burning, dyspareunia, dysuria, VHIS (all $p < 0.001$ ), FSFI ( $p = 0.001$ ), VMV ( $p < 0.0001$ )	4	dysuria and urinary frequency (one patient).

Table 1. Cont.

First Author, Year [ref]	Device Name	Study Type, Participants	Level of Evidence	Efficacy	Follow-up (mos)	Adverse Effects
Adabi et al. 2020 [49]	The fractional micro ablative CO <sub>2</sub> laser system (Smaxel)	Prospective cohort (VVA), n = 140, postmenopausal	Ш	VHIS: vaginal resilience, fluid, epithelial integrity, and lubrication impr ( <i>p</i> < 0.0001) FSFI: impr only in arousal and satisfaction status; QoL: impr somatic, social function, mental health components	1	None
Angioli et al., 2020 [50]	SmartXide2 V2LR, Monalisa Touch	Retrospective cohort (VVA), n = 165	Ш	Impr vaginal dryness (66%), burning (66%), dyspareunia (59%), pain at introitus (54%), itching (54%) (all $p < 0.00001$ )	1	None
Ghanbari et al., 2020 [51]	SmartXide2 V2LR, Monalisa Touch	Prospective observational (VVA), n = 47	П	Impr vaginal dryness, dyspareunia, vaginal discharge, itching (all $p < 0.001$ ).	2	None
Li et al., 2020 [52]	SmartXide2 V2LR, Monalisa Touch	Prospective cohort (GSM), n = 162; laser (n = 108) vs. estriol cream (n = 54)	11	Laser group: VHIS ( $p < 0.01$ ), VAS ( $p < 0.001$ ) impr; control group: VHIS ( $p < 0.05$ ), VAS ( $p < 0.001$ ). At 3-, 6-mo fu: no difference between groups ( $p < 0.05$ ).	12	None
Marin et al., 2020 [53]	Aphrodite	Prospective cohort (VVA), n = 50 (25 menopausal + 25 non-menopausal)	11	Impr FSFI and QoL ( <i>p</i> < 0.05 for both) at 3- and 6-mo fu	6	Mild itching, vaginal discharge, vaginal edema, "heating sensation".
Ruanphoo et Bunyavejchevin, 2020 [54]	SmartXide2 V2LR, Monalisa Touch	Double-blind RCT (VVA), n = 88 postmenopausal; laser (n = 44) vs. sham (n = 44)	Ι	Impr VHIS ( $p < 0.001$ ), VAS ( $p = 0.03$ ); more "very satisfied or satisfied" pts in laser group ( $p = 0.002$ )	3	Vaginal inflammation, pain post-procedure, vaginal bleeding.
Takacs et al., 2020 [55]	SmartXide2 V2LR, Monalisa Touch	Prospective cohort (VA), n = 52 (34 postmenopausal, 18 pre-menopausal)	11	Impr vaginal dryness in both premenopausal and postmenopausal groups (p < 0.01)	1	Not specified

Table 1. Cont.

First Author, Year [ref]	Device Name	Study Type, Participants	Level of Evidence	Efficacy	Follow-up (mos)	Adverse Effects
Sindou-Faurie et al. 2020 [56]	SmartXide2 V2LR, Monalisa Touch	Prospective cohort (GSM), n = 46	Ш	Impr vaginal dryness ( $p = 6.34 \times 10^{-6}$ ), dyspareunia ( $p = 0.001$ ), sensitivity during intercourse ( $p = 0.001$ ); pts able to achieve ( $p = 0.026$ ) and maintain ( $p =$ 0.018) lubrication during coitus	3	"Vaginal evisceration" in a BCS
Salvatore et al. 2020 [57]	SmartXide2 V2LR, Monalisa Touch	Double-blinded RCT (GSM), n = 58, laser (n = 28) vs. sham (n = 30)	Ι	Laser group: vaginal dryness, dyspareunia, itching, burning, dysuria, total FSFI impr; sham group: vaginal dryness, itching, and burning impr; dyspareunia & sexual dysfunction significantly lower in laser than sham group ( $p < 0.05$ )	4	None
Siliquini et al., 2021 [58]	SmartXide2 V2LR, Monalisa Touch	Retrospective cohort (GSM), n = 135, postmenopausal, BCS (n = 45), healthy women (n = 90)	Ш	Both groups: VHI VVHI, dyspareunia, and vaginal dryness impr; improvement lasted up to 12-mo fu and was slower in BCS than healthy women	12	None

Abbreviations: BCS, breast cancer survivors; DIVA, day-by-day impact of vaginal aging; FSDSr, female sexual distress scale revised; FSFI, Female Sexual Function Index; fu, follow-up; GSM, genitourinary syndrome of menopause; PGI-I, global impression of improvement; impr, significant improvement/significantly improved; mo, month; QoL, quality of life; SF-12, short form-12; RCT, randomized controlled trial; Rx, treatment; SUI, stress urinary incontinence; VAS, visual analog scale; VHIS, vaginal health index score; VMI, vaginal maturation index; VMV, vaginal maturation value; VRS, verbal rating scale; VVA, vulvovaginal atrophy; VVHI, vulvovaginal health index.

Table	1.	Cont.
-------	----	-------

Eligible studies showed only a low or negligible risk of bias. Selective reporting within a study was not identified. Publication bias, observer bias, bias relating to sponsorship from laser manufacturers, and the placebo effect are unlikely given the large number of adequately powered studies including RCTs with well-documented benefits. Studies utilized established subjective and objective instruments to quantify the improvement in symptoms and vaginal health. Subjective instruments included visual analog scale (VAS), verbal rating scale (VRS), and day-by-day impact of vaginal aging (DIVA). Objective instruments included vaginal health index score (VHIS) and vulvovaginal health index (VVHI). Various degrees of improvement of GSM symptoms were reported across all studies. There was no significant difference in the outcome between BCS and physiologic menopause patients [39].

Twenty-one studies (52.5%) evaluated sexual function and showed a significant improvement in total female sexual function index (FSFI) score posttreatment [19,21,25,26,29,33,35–39,41–43,45–49,53,57]. Patient satisfaction was evaluated through several instruments including the global impression of improvement (PGI-I). Patient satisfaction regarding the procedure was evaluated in 13 studies (32.5%) [20,22,24-27,31,32,34,41,43,47,54]. The effect of CO<sub>2</sub> laser therapy on quality of life (QoL) was evaluated in 6 studies [19,21,22,35,49,53]. Twenty-one studies (52.5%) reported that there were no adverse effects and 15 (37.5%) only mild adverse effects.

# 4. Discussion

#### 4.1. GSM Management

GSM can cause significant symptomatic aggravation and reduce self-esteem and confidence [59,60]. It can significantly compromise the QoL of postmenopausal women on a quotidian basis [61]. Furthermore, it has a negative effect on the sexual health of patients [62]. If untreated, GSM will likely worsen [10]. GSM is underdiagnosed, which is most commonly due to the failure of communication between health care providers. Patients often feel embarrassed and think that the condition due to aging. Furthermore, women are usually uninformed about the available therapies for GSM [62]. Therefore, enhanced contact and rapport between the patient and healthcare provider is crucial to patient education and therapy success [63]. The aim of treatment is the restoration of vaginal and vulvar tissue [64]. Topical non-hormonal therapy, including moisturizers and lubricants, is first-line therapy. Regular sexual activity is recommended [65]. Topical estrogen application may be beneficial in moderate and severe cases and could restore premenopausal histology. The effect is long-standing [65,66].

## 4.2. CO<sub>2</sub> Laser Mechanism of Rejuvenation

GSM is a major indication of noninvasive vulvovaginal rejuvenation. Patients not responding/being unsatisfied with previous local estrogen therapies are candidates for a noninvasive modality.  $FrCO_2$  is the most commonly used minimally invasive modality for vulvovaginal rejuvenation. The CO<sub>2</sub> laser light is absorbed by water, its chromophore, and transformed into thermal energy that results in tissue vaporization [67]. The laser energy application on vaginal tissue increases the temperature to 40 to 42 °C.  $FrCO_2$  laser delivers energy in microthermal zones. Columns of untreated skin tissue remain in between the microthermal zones and start a rapid tissue repair process that enhances the healing thus minimizing the risk of scarring [68,69]. As an inflammatory stage develops immediately after vulvovaginal treatment, most providers recommend waiting at least 2–3 days before resuming sexual activity.  $CO_2$  laser-induced tissue vaporization leads to collagen shrinkage, synthesis of new collagen, and increased vessel formation and growth factor production [3,4]. Histopathology of postmenopausal women after  $FrCO_2$  laser treatment demonstrated increased thickness of the vaginal epithelium with the formation of new papillae, increased extracellular matrix synthesis, increased angiogenesis, neocollagenesis, neoco

nesis, neoelastogenesis [22,32,70,71], and increased glycogen content [70]. Salvatore and colleagues showed enhanced vaginal tissue remodeling without damage to surrounding tissue [72]. FrCO<sub>2</sub> laser therapy decreases vaginal pH gradually, increases lactobacillus, and restores normal vaginal flora [73].

This systematic review analyzes the effects of  $CO_2$  laser therapy on symptoms, sexual function, and QoL.

## 4.3. Clinical Efficacy of CO<sub>2</sub> Laser Therapy for GSM

A significant improvement of vaginal status and GSM symptoms such as dyspareunia, vaginal dryness, itch or burning, and dysuria was documented across all studies. Along the same lines, vaginal health scores such as VHI and VHIS improved in all studies. The beneficial effects of therapy were noted already after the first laser session [34]. Symptomatic improvement was maintained in the follow-up period [29,34].

FrCO<sub>2</sub> laser therapy was compared with topical hormonal treatment and/or vaginal lubricant in 3 RCTs [37,46,47]. The study by Cruz et al. compared FrCO<sub>2</sub> laser with vaginal estriol and combination therapy groups [37]. VHIS improved significantly in all groups. The estriol group improved regarding vaginal dryness but the other groups showed improvement also in dyspareunia and burning. The combination group showed significant FSFI improvement while the laser group worsening of pain domain of FSFI. In the study by Politano et al., FrCO<sub>2</sub> laser was compared with vaginal promestriene and vaginal lubricant [46]. VHIS and VMI scores were significantly higher post-treatment in the laser group than promestriene and lubricant groups. However, total FSFI score did not differ among the three groups, although desire and lubrication domains improved in the FrCO<sub>2</sub> group. In the study by Paraiso et al. [47], patient satisfaction was higher in the laser than estrogen cream group but there was no difference in FSFI.

Data on the aesthetic outcome are scarce because only a few studies described the appearance of the vulvovaginal area after  $CO_2$  laser therapy. Complete vaginal resurfacing and hypertrophy of the vulvar tissues was noted 1-month post-treatment [22,30]. The improvement of vulvar and labial tissues could be maintained up to 5 months post-treatment [41]. It is noteworthy that 94% of patients reported an improvement in vaginal tightening [27].

## 4.4. CO<sub>2</sub> Laser Therapy for GSM: Effects on Sexual Function

Sexual function improved significantly post-therapy, as evidenced by an increased total FSI score. Improvement in sexual function is possibly related to a reduction of dyspareunia and improved lubrication and vaginal tightness following treatment [21,29]. A significant improvement in total FSFI score was documented even after one laser session [41]. Interestingly, the FSFI score increased for a period up to 24 months post-therapy [29,43]. Most studies showed an improvement in all FSFI domains. Forty-one percent of patients regained normal sexual function in one study [28], and 85% of sexually inactive patients resumed sexual activity in another [21]. Sexual activity can be resumed 1 to 3 days following the procedure, with no particular activity restriction [26,30].

## 4.5. CO<sub>2</sub> Laser Therapy for GSM: Adverse Effects, QoL, and Patient Satisfaction

Adverse effects were generally mild and included irritation of the introitus [25], itching [27,41,53], mild burning sensation, pain during probe movement [30], scant bleeding [26,35,38], dysuria [41,48], vaginal discharge [53], and vaginal infection [41]. The presence of only mild complications in our review and relevant databases (MAUDE, Bloomberg Law) contradicts the FDA safety warning regarding vaginal laser therapy [74]. Some complications could have been reported only to the FDA. As indicated by Guo et al., there are insufficient data to understand whether the adverse events represent a lack of efficacy, natural progression of disease, inappropriate device use, or true device-related harm, as the majority of post-treatment complaints are the symptoms of GSM for which the patients likely sought treatment [74]. The FDA warning may have been intended to prevent the marketing of vaginal laser treatments for cosmetic reasons or indications that are not

well-defined. However, vaginal laser therapy for cosmetic purposes should not be equated with laser treatment of a highly impactful medical condition (GSM) for which there are only few therapeutic options [74]. Healthcare providers should engage affected women in the decision-making process when considering vaginal laser therapy for GSM [74].

A significant improvement in QoL was documented in five studies [19,21,22,49,53]. Both physical and mental components of SF-12 instrument improved [19,21,49]. However, the study by Sokol and Karam did not show any effect of therapy on QoL [35]. QoL improvement was maintained up to 15 months post-therapy [34]. A very high level of patient satisfaction with the procedure was noted up to 8 months post-therapy [20,22,26,27,47], and most patients (52%) were 'satisfied' or 'very satisfied' at 11 months [24]. However, patient satisfaction fell from 63% to 25% between 18 and 24 months [32].

## 4.6. Limitations

There was a small number of RCTs, and only a handful of studies included cosmetic outcome. Many reports are limited by a short follow-up (i.e., <6 months in 70% of studies). No studies compared head-to-head  $FrCO_2$  to other energy-based modalities such as erbium:YAG laser or RF. Lastly, the studies included in this report used the same  $FrCO_2$  technology. The results of this technology may not be applied to other emerging laser devices marketed for GSM that use different  $CO_2$  technologies (e.g., differing energy settings and handpieces) that may affect the laser-tissue interaction.

# 5. Conclusions and Future Directions

CO<sub>2</sub> laser therapy for GSM shows good efficacy and safety. This modality has the potential to advance female sexual wellness. Patient satisfaction was high in the studies included in this systematic review. However, more randomized, sham-controlled trials are required. Furthermore, there is a large gap in level I evidence [75]. The number of sessions required has not been standardized because studies were performed in different populations and inclusion criteria varied significantly among the studies. More research into the number of sessions required would help determine the cost-effectiveness of the procedure. Objective standards pertaining to time to orgasm, vulvovaginal appearance, vaginal laxity, vaginal lubrication, and changes that occur in the vaginal wall are also lacking [75]. Lastly, the improvement in clinical findings should be confirmed with histopathologic studies to provide more robust data [76].

There are insufficient data to compare the efficacy of FrCO<sub>2</sub> laser therapy with topical hormonal and non-hormonal treatments. In two RCTs included in this systematic review, FrCO<sub>2</sub> seemed to fare better [46] or was associated with higher patient satisfaction [47] but the effect on FSFI did not differ from that of topical treatment. Further studies may help identify groups of patients that are likely to respond better to FrCO<sub>2</sub> than topical treatments. Whether FrCO<sub>2</sub> laser therapy may exert a synergistic effect with systemic and/or local hormonal/non-hormonal treatments, energy-based devices and other modalities (e.g., PRP) to treat GMS requires further investigation.

Lastly, there is a lack of studies comparing  $FrCO_2$  laser therapy with other energybased devices such as erbium:YAG laser and RF for vulvovaginal rejuvenation. There is an ongoing RCT on 88 postmenopausal patients that compares  $FrCO_2$  to photothermal erbium:YAG laser for GSM with a 12-month follow-up period [77]. A comparison of  $FrCO_2$  with RF is worth pursuing especially as transcutaneous, temperature-controlled RF yielded recently excellent results in female genital appearance, sexual dysfunction, and SUI [78]. Patient satisfaction was high in the study. RF is a nonablative technology whereas  $FrCO_2$  causes sloughing of the vaginal epithelium; therefore, the recovery time before the patient can undertake sexual activity may be longer with  $FrCO_2$  than RF therapy. A head-to-head comparison between  $FrCO_2$  laser and RF is required regarding adverse effects, healing/recovery time before sexual activity can be resumed, number of sessions needed, and cost involved. **Author Contributions:** Conceptualization, T.M. and G.K.; writing original—draft preparation, all authors T.M., A.M. and G.K.; writing review and editing, T.M. and G.K.; supervision, G.K. All authors have read and agreed to the published version of the manuscript.

Funding: This research received no external funding.

Institutional Review Board Statement: Not applicable.

Informed Consent Statement: Not applicable.

Conflicts of Interest: The authors declare no conflict of interest.

# References

- 1. Iosif, C.S.; Batra, S.; Ek, A.; Åstedt, B. Estrogen receptors in the human female lower urinary tract. *Am. J. Obstet. Gynaecol.* **1981**, 141, 817–820. [CrossRef]
- Portman, D.J.; Gass, M.L.S. Genitourinary syndrome of menopause: New terminology for vulvovaginal atrophy from the international society for the study of womens sexual health and the North American Menopause Society. *Climacteric* 2014, 17, 557–563. [CrossRef]
- 3. Briggs, P. Genitourinary syndrome of menopause. *Post Reprod. Health* **2019**, *26*, 111–114. [CrossRef]
- 4. Hulmes, D.J. Building collagen molecules, fibrils, and suprafibrillar structures. J. Struct. Biol. 2002, 137, 2–10. [CrossRef]
- Palma, F.; Xholli, A.; Cagnacci, A. The most bothersome symptom of vaginal atrophy: Evidence from the observational AGATA Study. *Maturitas* 2018, 108, 18–23. [CrossRef] [PubMed]
- 6. Palacios, S.; Nappi, R.E.; Bruyniks, N.; Particco, M.; Panay, N. The European Vulvovaginal Epidemiological Survey (EVES): Prevalence, symptoms and impact of vulvovaginal atrophy of menopause. *Climacteric* **2018**, *21*, 286–291. [CrossRef]
- 7. Bride, M.B.M.; Rhodes, D.J.; Shuster, L.T. Vulvovaginal atrophy. *Mayo. Clin. Proc.* 2010, 85, 87–94. [CrossRef]
- Kim, H.-K.; Kang, S.-Y.; Chung, Y.-J.; Kim, J.-H.; Kim, M.-R. The recent review of the genitourinary syndrome of menopause. J. Menopausal Med. 2015, 21, 65. [CrossRef]
- 9. Murina, F.; Francesco, S.D.; Oneda, S. Vulvar vestibular effects of ospemifene: A pilot study. *Gynecol. Endocrinol.* **2018**, 34, 631–635. [CrossRef] [PubMed]
- Moral, E.; Delgado, J.L.; Carmona, F.; Caballero, B.; Guillán, C.; González, P.M.; Suárez-Almarza, J.; Velasco-Ortega, S.; Nieto, C. Genitourinary syndrome of menopause. prevalence and quality of life in spanish postmenopausal women. *GENISSE Study. Climacteric* 2018, 21, 167–173. [CrossRef]
- 11. Barbara, G.; Facchin, F.; Buggio, L.; Alberico, D.; Frattaruolo, M.; Kustermann, A. Vaginal rejuvenation: Current perspectives. *Int. J. Womens Health* **2017**, *9*, 513–519. [CrossRef]
- 12. Karcher, C.; Sadick, N. Vaginal rejuvenation using energy-based devices. Int. J. Womens Dermatol. 2016, 2, 85-88. [CrossRef]
- Desai, S.A.; Kroumpouzos, G.; Sadick, N. Vaginal rejuvenation: From scalpel to wands. Int. J. Womens Dermatol. 2019, 5, 79–84. [CrossRef]
- 14. Qureshi, A.A.; Tenenbaum, M.M.; Myckatyn, T.M. Nonsurgical vulvovaginal rejuvenation with radiofrequency and laser devices: A literature review and comprehensive update for aesthetic surgeons. *Aesthet. Surg. J.* **2017**, *38*, 302–311. [CrossRef] [PubMed]
- 15. Gambacciani, M.; Palacios, S. Laser therapy for the restoration of vaginal function. Maturitas 2017, 99, 10–15. [CrossRef] [PubMed]
- 16. ACOG Committee. Vaginal "rejuvenation" and cosmetic vaginal procedures. *Obstet. Gynecol.* **2007**, *110*, 737–738. [CrossRef]
- RANZCOG. Women's Health Committee. Vaginal 'rejuvenation' and cosmetic vaginal procedures. *Aust. NZ J. Obstet. Gynaecol.* 2019. [CrossRef]
- 18. Center for Devices and Radiological Health. FDA Warns against Energy-Based Devices to Perform Vaginal Rejuvenation. Available online: https://www.fda.gov/medical-devices/safety-communications/fda-warns-against-use-energy-based-devices-perform-vaginal-rejuvenation-or-vaginal-cosmetic (accessed on 16 April 2021).
- Salvatore, S.; Maggiore, U.L.R.; Origoni, M.; Parma, M.; Quaranta, L.; Sileo, F.; Cola, A.; Baini, I.; Ferrero, S.; Candiani, M.; et al. Microablative fractional CO<sub>2</sub> laser improves dyspareunia related to vulvovaginal atrophy: A pilot study. *J. Endometr. Pelvic Pain Disord.* 2014, *6*, 150–156. [CrossRef]
- 20. Salvatore, S.; Nappi, R.E.; Zerbinati, N.; Calligaro, A.; Ferrero, S.; Origoni, M.; Candiani, M.; Maggiore, U.L.R. A 12-week treatment with fractional CO<sub>2</sub> laser for vulvovaginal atrophy: A pilot study. *Climacteric* **2014**, *17*, 363–369. [CrossRef]
- Salvatore, S.; Nappi, R.E.; Parma, M.; Chionna, R.; Lagona, F.; Zerbinati, N.; Ferrero, S.; Origoni, M.; Candiani, M.; Leone Roberti Maggiore, U. Sexual function after fractional microablative CO<sub>2</sub> laser in women with vulvovaginal atrophy. *Climacteric* 2014, 18, 219–225. [CrossRef]
- 22. Perino, A.; Calligaro, A.; Forlani, F.; Tiberio, C.; Cucinella, G.; Svelato, A.; Saitta, S.; Calagna, G. Vulvo-vaginal atrophy: A new treatment modality using thermoablative fractional CO<sub>2</sub> laser. *Maturitas* **2015**, *80*, 296–301. [CrossRef] [PubMed]
- Pagano, T.; Rosa, P.D.; Vallone, R.; Schettini, F.; Arpino, G.; Placido, S.D.; Nazzaro, G.; Locci, M.; Placido, G.D. Fractional microablative CO<sub>2</sub> laser for vulvovaginal atrophy in women treated with chemotherapy and/or hormonal therapy for breast cancer: A retrospective study. *Menopause* 2016, 23, 1108–1113. [CrossRef]

- Pieralli, A.; Fallani, M.G.; Becorpi, A.; Bianchi, C.; Corioni, S.; Longinotti, M.; Tredici, Z.; Guaschino, S. Fractional CO<sub>2</sub> laser for vulvovaginal atrophy (VVA) dyspareunia relief in breast cancer survivors. *Arch. Gynecol. Obstet.* 2016, 294, 841–846. [CrossRef] [PubMed]
- 25. Pitsouni, E.; Grigoriadis, T.; Tsiveleka, A.; Zacharakis, D.; Salvatore, S.; Athanasiou, S. Microablative fractional CO<sub>2</sub> laser therapy and the genitourinary syndrome of menopause: An observational study. *Maturitas* **2016**, *94*, 131–136. [CrossRef]
- Sokol, E.R.; Karram, M.M. An assessment of the safety and efficacy of a fractional CO<sub>2</sub> laser system for the treatment of vulvovaginal atrophy. *Menopause* 2016, 23, 1102–1107. [CrossRef]
- 27. Arroyo, C. Fractional CO<sub>2</sub> laser treatment for vulvovaginal atrophy symptoms and vaginal rejuvenation in perimenopausal women. *Int. J. Womens Health* **2017**, *9*, 591–595. [CrossRef] [PubMed]
- Athanasiou, S.; Pitsouni, E.; Falagas, M.E.; Salvatore, S.; Grigoriadis, T. CO<sub>2</sub> laser for the genitourinary syndrome of menopause. How many laser sessions? *Maturitas* 2017, 104, 24–28. [CrossRef]
- Behnia-Willison, F.; Sarraf, S.; Miller, J.; Mohamadi, B.; Care, A.S.; Lam, A.; Willison, N.; Behnia, L.; Salvatore, S. Safety and long-term efficacy of fractional CO<sub>2</sub> laser treatment in women suffering from genitourinary syndrome of menopause. *Eur. J. Obstet. Gynecol. Reprod. Biol.* 2017, 213, 39–44. [CrossRef]
- Filippini, M.; Duca, E.D.; Negosanti, F.; Bonciani, D.; Negosanti, L.; Sannino, M.; Cannarozzo, G.; Nisticò, S.P. Fractional CO<sub>2</sub> laser: From skin rejuvenation to vulvo-vaginal reshaping. *Photomed. Laser Surg.* 2017, 35, 171–175. [CrossRef]
- Pagano, I.; Gieri, S.; Nocera, F.; Scibilia, G.; Fraggetta, F.; Galia, A.; Gioè, M.; Pecorino, B.; Scollo, P. Evaluation of the CO<sub>2</sub> laser therapy on vulvo-vaginal atrophy (VVA) in oncological patients: Preliminary results. J. Cancer Ther. 2017, 8, 452–463. [CrossRef]
- Pieralli, A.; Bianchi, C.; Longinotti, M.; Corioni, S.; Auzzi, N.; Becorpi, A.; Fallani, M.G.; Cariti, G.; Petraglia, F. Long-term reliability of fractioned CO<sub>2</sub> Laser as a treatment for vulvovaginal atrophy (VVA) symptoms. *Arch. Gynecol. Obstet.* 2017, 296, 973–978. [CrossRef]
- 33. Pitsouni, E.; Grigoriadis, T.; Falagas, M.; Tsiveleka, A.; Salvatore, S.; Athanasiou, S. Microablative fractional CO<sub>2</sub> laser for the genitourinary syndrome of menopause: Power of 30 or 40 w? *Lasers Med. Sci.* **2017**, *32*, 1865–1872. [CrossRef]
- 34. Siliquini, G.P.; Tuninetti, V.; Bounous, V.E.; Bert, F.; Biglia, N. Fractional CO<sub>2</sub> laser therapy: A new challenge for vulvovaginal atrophy in postmenopausal women. *Climacteric* **2017**, *20*, 379–384. [CrossRef]
- 35. Sokol, E.R.; Karram, M.M. Use of a novel fractional CO<sub>2</sub> laser for the treatment of genitourinary syndrome of menopause: 1-year outcomes. *Menopause* **2017**, *24*, 810–814. [CrossRef]
- Becorpi, A.; Campisciano, G.; Zanotta, N.; Tredici, Z.; Guaschino, S.; Petraglia, F.; Pieralli, A.; Sisti, G.; Seta, F.D.; Comar, M. Fractional CO<sub>2</sub> laser for genitourinary syndrome of menopause in breast cancer survivors: Clinical, immunological, and microbiological aspects. *Lasers Med. Sci.* 2018, *33*, 1047–1054. [CrossRef]
- Cruz, V.L.; Steiner, M.L.; Pompei, L.M.; Strufaldi, R.; Fonseca, F.L.A.; Santiago, L.H.S.; Wajsfeld, T.; Fernandes, C.E. Randomized, double-blind, placebo-controlled clinical trial for evaluating the efficacy of fractional CO<sub>2</sub> laser compared with topical estriol in the treatment of vaginal atrophy in postmenopausal women. *Menopause* 2018, 25, 21–28. [CrossRef]
- 38. Eder, S.E. Early effect of fractional CO<sub>2</sub> laser treatment in post-menopausal women with vaginal atrophy. *Laser Ther.* **2018**, 27, 41–47. [CrossRef]
- 39. Gittens, P.; Mullen, G. The effects of fractional microablative CO<sub>2</sub> laser therapy on sexual function in postmenopausal women and women with a history of breast cancer treated with endocrine therapy. *J. Cosmet. Laser Ther.* **2018**, *21*, 127–131. [CrossRef]
- 40. Pagano, T.; Rosa, P.D.; Vallone, R.; Schettini, F.; Arpino, G.; Giuliano, M.; Lauria, R.; Santo, I.D.; Conforti, A.; Gallo, A.; et al. Fractional microablative CO<sub>2</sub> laser in breast cancer survivors affected by iatrogenic vulvovaginal atrophy after failure of nonestrogenic local treatments: A retrospective study. *Menopause* **2018**, *25*, 657–662. [CrossRef]
- 41. Samuels, J.B.; Garcia, M.A. Treatment to external labia and vaginal canal with CO<sub>2</sub> laser for symptoms of vulvovaginal atrophy in postmenopausal women. *Aesthet. Surg. J.* **2018**, *39*, 83–93. [CrossRef]
- Athanasiou, S.; Pitsouni, E.; Grigoriadis, T.; Zacharakis, D.; Falagas, M.E.; Salvatore, S.; Protopapas, A.; Loutradis, D. Microablative fractional CO<sub>2</sub> laser for the genitourinary syndrome of menopause: Up to 12-month results. *Menopause* 2019, 26, 248–255. [CrossRef]
- 43. Eder, S.E. Long-term safety and efficacy of fractional CO<sub>2</sub> laser treatment in post-menopausal women with vaginal atrophy. *Laser Ther.* **2019**, *28*, 103–109. [CrossRef] [PubMed]
- Filippini, M.; Luvero, D.; Salvatore, S.; Pieralli, A.; Montera, R.; Plotti, F.; Candiani, M.; Angioli, R. Efficacy of fractional CO<sub>2</sub> laser treatment in postmenopausal women with genitourinary syndrome: A multicenter study. *Menopause* 2019, 27, 43–49. [CrossRef] [PubMed]
- 45. Pearson, A.; Booker, A.; Tio, M.; Marx, G. Vaginal CO<sub>2</sub> laser for the treatment of vulvovaginal atrophy in women with breast cancer: LAAVA pilot study. *Breast Cancer Res. Treat.* **2019**, 178, 135–140. [CrossRef]
- 46. Politano, C.A.; Costa-Paiva, L.; Aguiar, L.B.; Machado, H.C.; Baccaro, L.F. Fractional CO<sub>2</sub> laser versus promestriene and lubricant in genitourinary syndrome of menopause: A randomized clinical trial. *Menopause* **2019**, *26*, 833–840. [CrossRef]
- 47. Paraiso, M.F.R.; Ferrando, C.A.; Sokol, E.R.; Rardin, C.R.; Matthews, C.A.; Karram, M.M.; Iglesia, C.B. A randomized clinical trial comparing vaginal laser therapy to vaginal estrogen therapy in women with genitourinary syndrome of menopause: The VeLVET trial. *Menopause* **2019**, *27*, 50–56. [CrossRef]

- Tovar-Huamani, J.; Mercado-Olivares, F.; Grandez-Urbina, J.A.; Pichardo-Rodriguez, R.; Tovar-Huamani, M.; García-Perdomo, H. Efficacy of fractional CO<sub>2</sub> laser in the treatment of genitourinary syndrome of menopause in Latin-American population: First Peruvian experience. *Lasers Surg. Med.* 2019, *51*, 509–515. [CrossRef]
- Adabi, K.; Golshahi, F.; Niroomansh, S.; Razzaghi, Z.; Ghaemi, M. Effect of the fractional CO<sub>2</sub> laser on the quality of life, general health, and genitourinary symptoms in postmenopausal women with vaginal atrophy: A prospective cohort. *J. Lasers Med. Sci.* 2020, *11*, 65–69. [CrossRef]
- Angioli, R.; Stefano, S.; Filippini, M.; Pieralli, A.; Montera, R.; Plotti, F.; Gatti, A.; Bartolone, M.; Luvero, D. Effectiveness of CO<sub>2</sub> laser on urogenital syndrome in women with a previous gynecological neoplasia: A multicentric study. *Int. J. Gynecol. Cancer* 2020, *30*, 590–595. [CrossRef]
- 51. Ghanbari, Z.; Sohbati, S.; Eftekhar, T.; Sahebi, L.; Darvish, S.; Alasiri, S.; Pasikhani, M.D. Fractional CO<sub>2</sub> laser for treatment of vulvovaginal atrophy: A short time follow-up. *J. Family Reprod. Health* **2020**, *14*, 68–73. [CrossRef]
- Li, J.; Li, H.; Zhou, Y.; Xie, M.; Miao, Y.; Wang, L.; Zhao, Y.; Ying, T.; Hu, Y.; Chen, Y.; et al. The fractional CO2 laser for the treatment of genitourinary syndrome of menopause: A prospective multicenter cohort study. *Lasers Surg. Med.* 2021, 53, 647–653. [CrossRef]
- 53. Marin, J.; Lipa, G.; Dunet, E. The results of new low dose fractional CO<sub>2</sub> laser—A prospective clinical study in France. *J. Gynecol. Obstet. Hum. Reprod.* **2020**, *49*, 101614. [CrossRef]
- 54. Ruanphoo, P.; Bunyavejchevin, S. Treatment for vaginal atrophy using microablative fractional CO<sub>2</sub> laser: A randomized double-blinded sham-controlled trial. *Menopause* **2020**, *27*, 858–863. [CrossRef]
- 55. Takacs, P.; Sipos, A.G.; Kozma, B.; Cunningham, T.D.; Larson, K.; Lampé, R.; Poka, R. The effect of vaginal microablative fractional CO<sub>2</sub> laser treatment on vaginal cytology. *Lasers Surg. Med.* **2020**, *52*, 708–712. [CrossRef]
- 56. Sindou-Faurie, T.; Louis-Vahdat, C.; Cheikh, E.O.E.; Canlorbe, G.; Mergui, J.L.; Uzan, C.; Azaïs, H. Evaluation of the efficacy of fractional CO<sub>2</sub> laser in the treatment of vulvar and vaginal menopausal symptoms. *Arch. Gynecol. Obstet.* 2020, 303, 955–963. [CrossRef]
- 57. Salvatore, S.; Pitsouni, E.; Grigoriadis, T.; Zacharakis, D.; Pantaleo, G.; Candiani, M.; Athanasiou, S. CO<sub>2</sub> laser and the genitourinary syndrome of menopause: A randomized sham-controlled trial. *Climacteric* **2020**, *24*, 187–193. [CrossRef] [PubMed]
- 58. Siliquini, G.P.; Bounous, V.E.; Novara, L.; Giorgi, M.; Bert, F.; Biglia, N. Fractional CO<sub>2</sub> vaginal laser for the genitourinary syndrome of menopause in breast cancer survivors. *Breast J.* **2021**, *27*, 448–455. [CrossRef] [PubMed]
- 59. Jannini, E.A.; Nappi, R.E. Couplepause: A new paradigm in treating sexual dysfunction during menopause and andropause. *Sex Med. Rev.* **2018**, *6*, 384–395. [CrossRef] [PubMed]
- 60. Nappi, R.E.; Kokot-Kierepa, M. Vaginal Health: Insights, views & attitudes (VIVA)–results from an international survey. *Climacteric* **2011**, *15*, 36–44.
- 61. Nappi, R.E.; Palacios, S.; Bruyniks, N.; Particco, M.; Panay, N. The burden of vulvovaginal atrophy on womens daily living: Implications on quality of life from a face-to-face real-life survey. *Menopause* **2019**, *26*, 485–491. [CrossRef]
- 62. Nappi, R.E.; Particco, M.; Biglia, N.; Cagnacci, A.; Carlo, C.D.; Luisi, S.; Paoletti, A.M. Attitudes and perceptions towards vulvar and vaginal atrophy in italian post-menopausal women: Evidence from the European REVIVE survey. *Maturitas* **2016**, *91*, 74–80. [CrossRef]
- 63. Kagan, R.; Kellogg-Spadt, S.; Parish, S.J. Practical treatment considerations in the management of genitourinary syndrome of menopause. *Drugs Aging* **2019**, *36*, 897–908. [CrossRef] [PubMed]
- 64. Tadir, Y.; Gaspar, A.; Lev-Sagie, A.; Alexiades, M.; Alinsod, R.; Bader, A.; Calligaro, A.; Elias, J.A.; Gambaciani, M.; Gaviria, J.E.; et al. Light and energy based therapeutics for genitourinary syndrome of menopause: Consensus and controversies. *Lasers Surg. Med.* **2017**, *49*, 137–159. [CrossRef] [PubMed]
- 65. The North American Menopause Society. Management of symptomatic vulvovaginal atrophy: 2013 position statement. *Menopause* 2013, 20, 888–892. [CrossRef] [PubMed]
- 66. Palacios, S.; Castelo-Branco, C.; Currie, H.; Mijatovic, V.; Nappi, R.E.; Simon, J.; Rees, M. Update on management of genitourinary syndrome of menopause: A practical guide. *Maturitas* **2015**, *82*, 308–313. [CrossRef]
- 67. Tanzi, E.L.; Lupton, J.R.; Alster, T.S. Lasers in dermatology: Four decades of progress. J. Am. Acad Dermatol. 2003, 49, 1–34. [CrossRef]
- 68. Xu, Y.; Deng, Y. Ablative fractional CO<sub>2</sub> laser for facial atrophic acne scars. Facial Plast. Surg. 2018, 34, 205–219. [CrossRef]
- 69. Ansari, F.; Sadeghi-Ghyassi, F.; Yaaghoobian, B. The clinical effectiveness and cost-effectiveness of fractional CO<sub>2</sub> laser in acne scars and skin rejuvenation: A meta-analysis and economic evaluation. *J. Cosmet. Laser Ther.* **2018**, *20*, 248–251. [CrossRef]
- Zerbinati, N.; Serati, M.; Origoni, M.; Candiani, M.; Iannitti, T.; Salvatore, S.; Marotta, F.; Calligaro, A. Microscopic and ultrastructural modifications of postmenopausal atrophic vaginal mucosa after fractional carbon dioxide laser treatment. *Lasers Med. Sci.* 2014, *30*, 429–436. [CrossRef]
- Salvatore, S.; França, K.; Lotti, T.; Parma, M.; Palmieri, S.; Candiani, M.; Deste, E.; Viglio, S.; Cornaglia, A.I.; Farina, A.; et al. Early regenerative modifications of human postmenopausal atrophic vaginal mucosa following fractional CO<sub>2</sub> laser treatment. *Open Access Maced. J. Med. Sci.* 2018, 6, 6–14. [CrossRef]
- 72. Salvatore, S.; Maggiore, U.L.R.; Athanasiou, S.; Origoni, M.; Candiani, M.; Calligaro, A.; Zerbinati, N. Histological study on the effects of microablative fractional CO<sub>2</sub> laser on atrophic vaginal tissue. *Menopause* **2015**, *22*, 845–849. [CrossRef] [PubMed]

- 73. Athanasiou, S.; Pitsouni, E.; Antonopoulou, S.; Zacharakis, D.; Salvatore, S.; Falagas, M.E.; Grigoriadis, T. The effect of microablative fractional CO<sub>2</sub> laser on vaginal flora of postmenopausal women. *Climacteric* **2016**, *19*, 512–518. [CrossRef]
- 74. Guo, J.Z.; Souders, C.; Mcclelland, L.; Anger, J.T.; Scott, V.C.; Eilber, K.S.; Ackerman, A.L. Vaginal laser treatment of genitourinary syndrome of menopause: Does the evidence support the FDA safety communication? *Menopause* **2020**, *27*, 1177–1184. [CrossRef]
- 75. Preminger, B.A.; Kurtzman, J.S.; Dayan, E.A. Systematic review of nonsurgical vulvovaginal restoration devices: An evidencebased examination of safety and efficacy. *Plast Reconstr. Surg.* **2020**, *146*, 552e–564e. [CrossRef] [PubMed]
- 76. Desai, A.S.; Kroumpouzos, G. Histological changes of the female genitalia using energy-based devices. In *Surgical Manual of Cosmetic Medicine and Surgery*; Thomas, M., James, N., Eds.; Jaypee Publishers: New Delhi, India, 2020.
- 77. Flint, R.; Cardozo, L.; Grigoriadis, T.; Rantell, A.; Pitsouni, E.; Athanasiou, S. Rationale and design for fractional microablative CO<sub>2</sub> laser versus photothermal non-ablative Erbium:YAG laser for the management of genitourinary syndrome of menopause: A non-inferiority, single-blind randomized controlled trial. *Climacteric* 2019, 22, 307–311. [CrossRef] [PubMed]
- 78. Desai, A.S.; Vakil, Z.; Kroumpouzos, G. Transcutaneous temperature-controlled radiofrequency treatment: Improvement in female genital appearance, sexual dysfunction, and stress urinary incontinence. *Aesthet. Surg. J.* **2021**. [CrossRef]